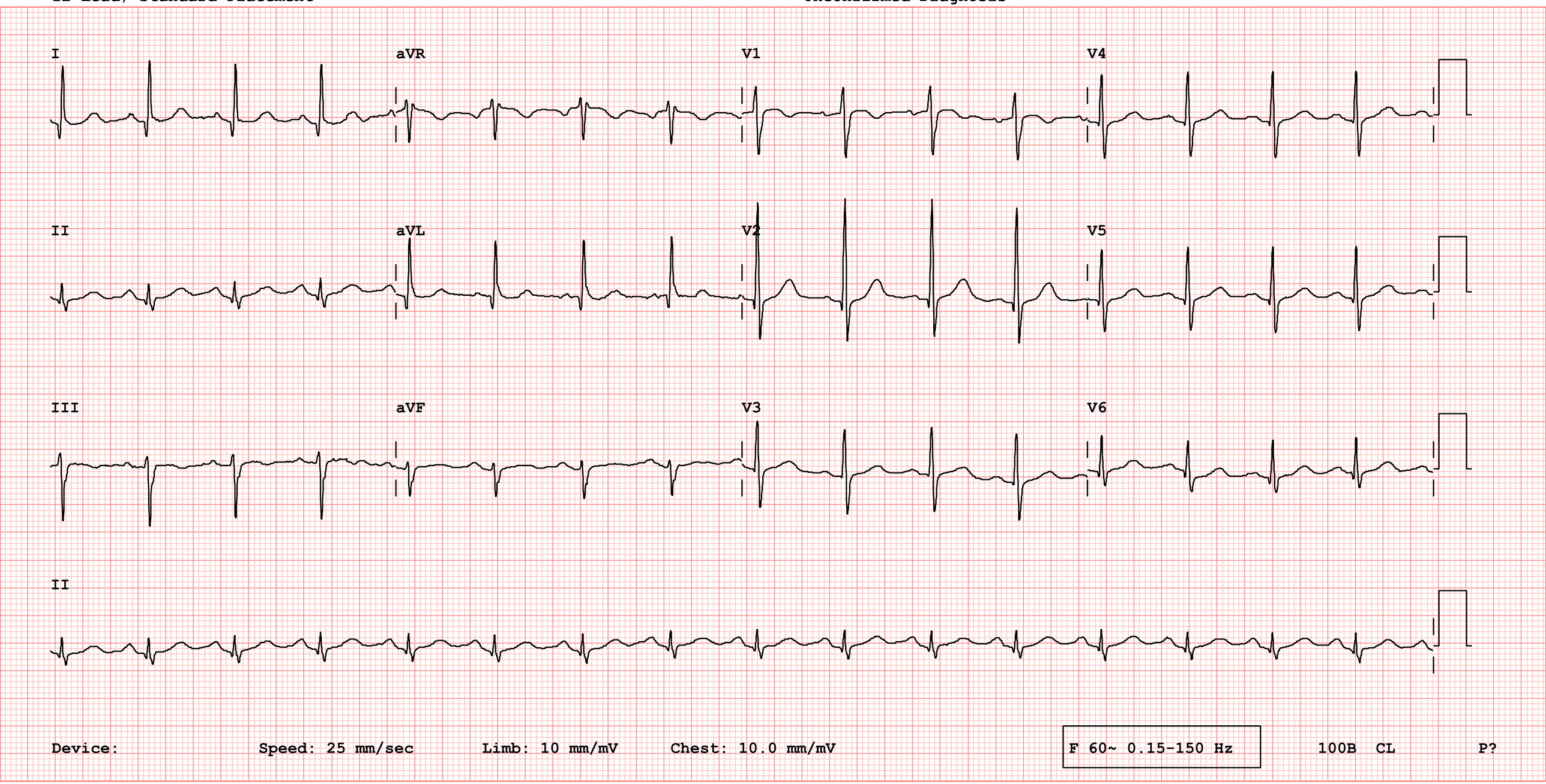
ANNA JOHN 18/04/2022 10:49:29

56 Years Female SRINIVASA HEART CENTRE,HNK,WGL.

Rate	96	. SINUS RHYTHM	normal P axis, V-rate 50- 99
RR	625	. LEFT AXIS DEVIATION	QRS axis (-30,-90)
PR	166	. ABNORMAL R-WAVE PROGRESSION, EARLY TRANSITION	QRS area>0 in V2
QRSD	89		
QT	352		
QTcB	445		
QTcF	412		
--AXIS--			
P	49		
QRS	-32		
T	34		

- OTHERWISE NORMAL ECG -

12 Lead; Standard Placement Unconfirmed Diagnosis



Device: Speed: 25 mm/sec Limb: 10 mm/mV Chest: 10.0 mm/mV F 60~ 0.15-150 Hz 100B CL P?